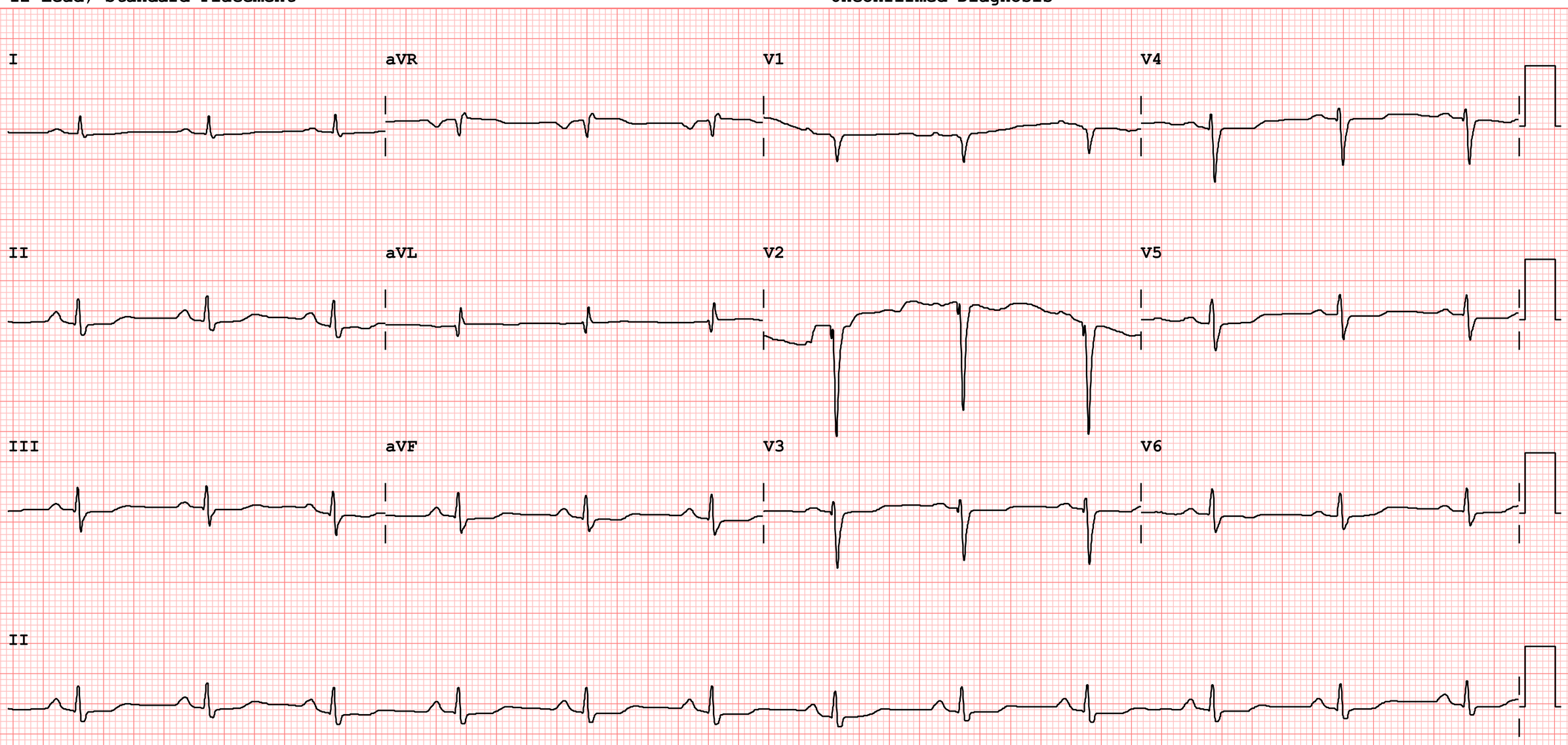
DAMERA JALENDAR 21/08/2024 16:04:39

38 Years Male SRINIVASA HEART CENTRE,HNK,WGL.

Rate	72	. SINUS RHYTHM.....normal P axis, V-rate 50- 99
RR	833	. ANTEROSEPTAL INFARCT, OLD.....Q >40mS, V1-V2
PR	184	. NONSPECIFIC T ABNORMALITIES, LATERAL LEADS.....T <-0.10mV, I aVL V5 V6
QRSD	91	. BASELINE WANDER IN LEAD(S) V1
QT	383	
QTcB	420	
QTcF	407	
--AXIS--		
P	63	
QRS	31	
T	-59	

- ABNORMAL ECG -

12 Lead; Standard Placement Unconfirmed Diagnosis



Device: Speed: 25 mm/sec Limb: 10 mm/mV Chest: 10.0 mm/mV F 60~ 0.15-150 Hz 100B CL P?